

# Case BAPSCARCARE: Keloid scar after road trauma

## 1. Case study description

patient age	38 years
gender	female
cause	soft tissue loss on the right external malleolus after accident
why scar treatment	keloid scar
start scar treatment	3 months after accident
therapy	7 months BAPSCARCARE T (during the night) in combination with BAPSCARCARE gel (during daytime)

## 2. Evolution of the scar



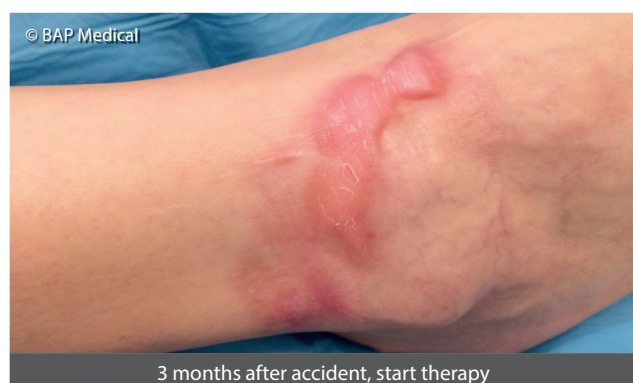

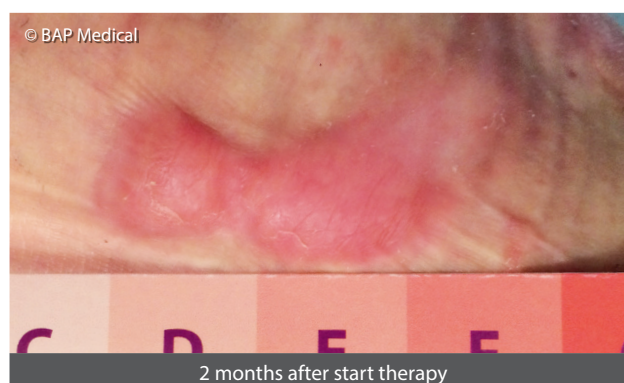

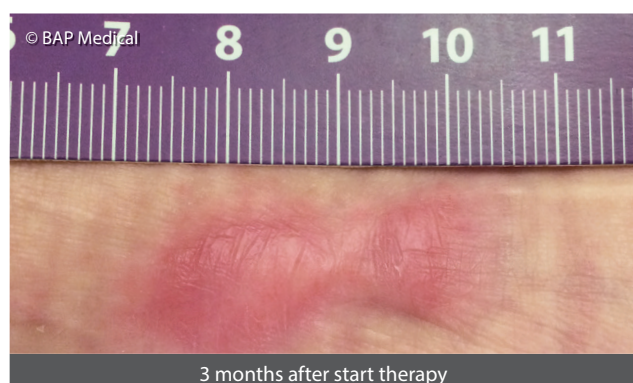

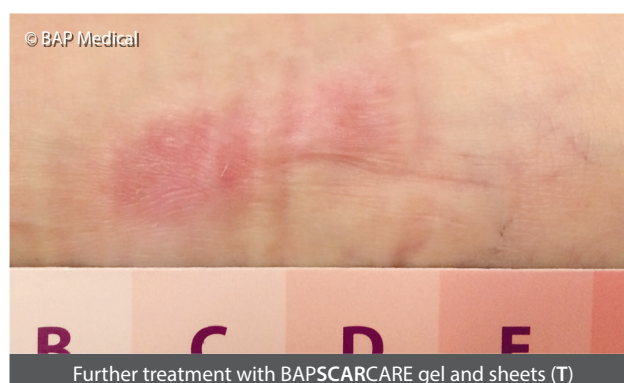

## 3. Conclusions medical team

- Significant reduced thickness
- Improved vascularity
- Improved pliability of the skin

## 4. Patient experience

- Improved overall appearance of the scar
- Both BAPSCARCARE T and BAPSCARCARE gel are easy to apply
- BAPSCARCARE gel is invisible and non-sticky after application
- Choice for using gel during the day because of wet environment (fitness instructor)

Case study: Prof. C.M. Durante MD, Istituto Estetico Italiano and G. Ciprandi, MD, PhD, Ospedale Pediatrico Bambino Gesù, Roma, Italy  
If you would like more information about this case study, please send us an email: [ciemmedi@gmail.com](mailto:ciemmedi@gmail.com)